

Femoral bone lesions - Postsurgical

Steven Yevich, MD MPH
MD Anderson Cancer Center
Houston, Texas

Patient 1

Lytic recurrence – metastatic renal cell carcinoma



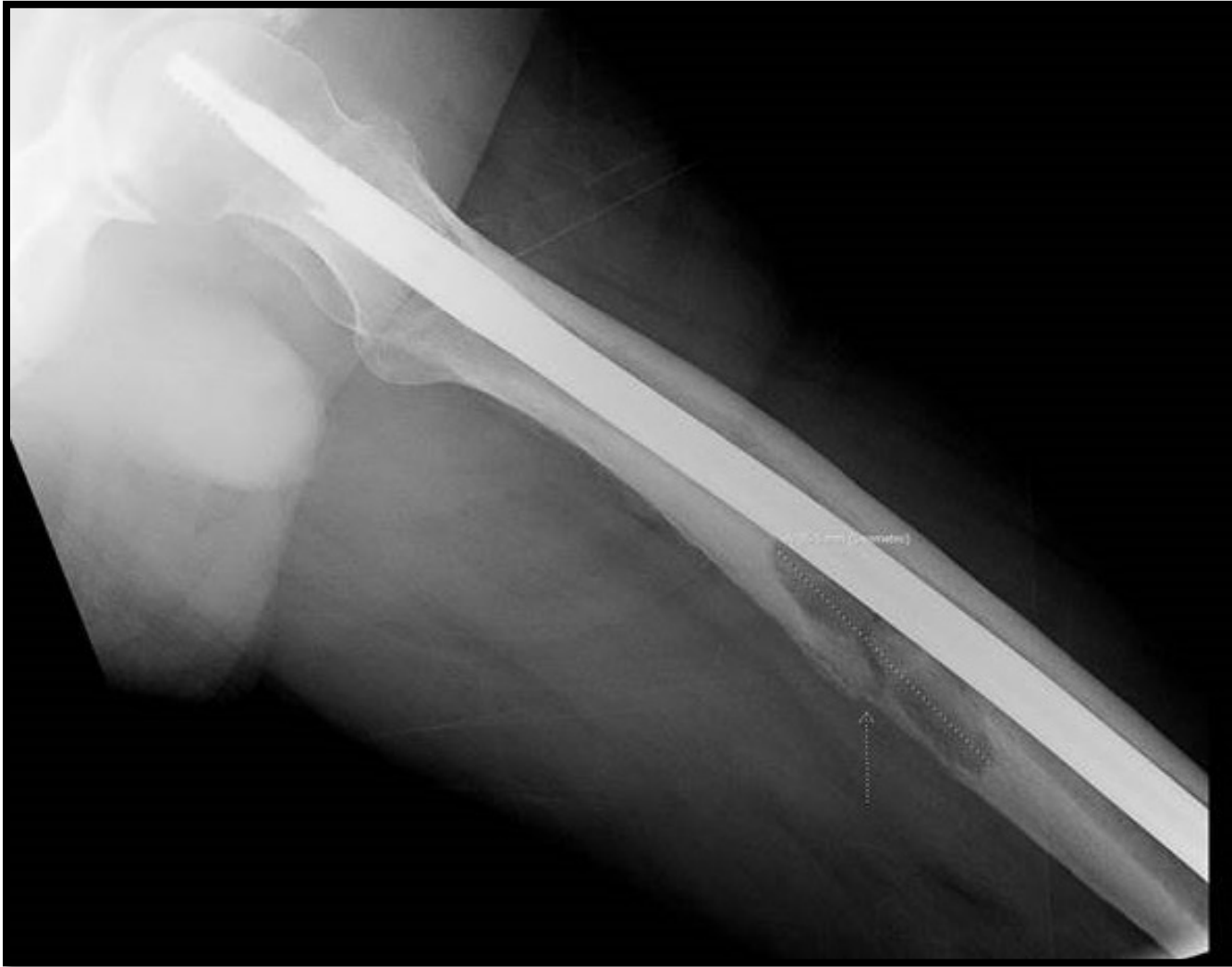

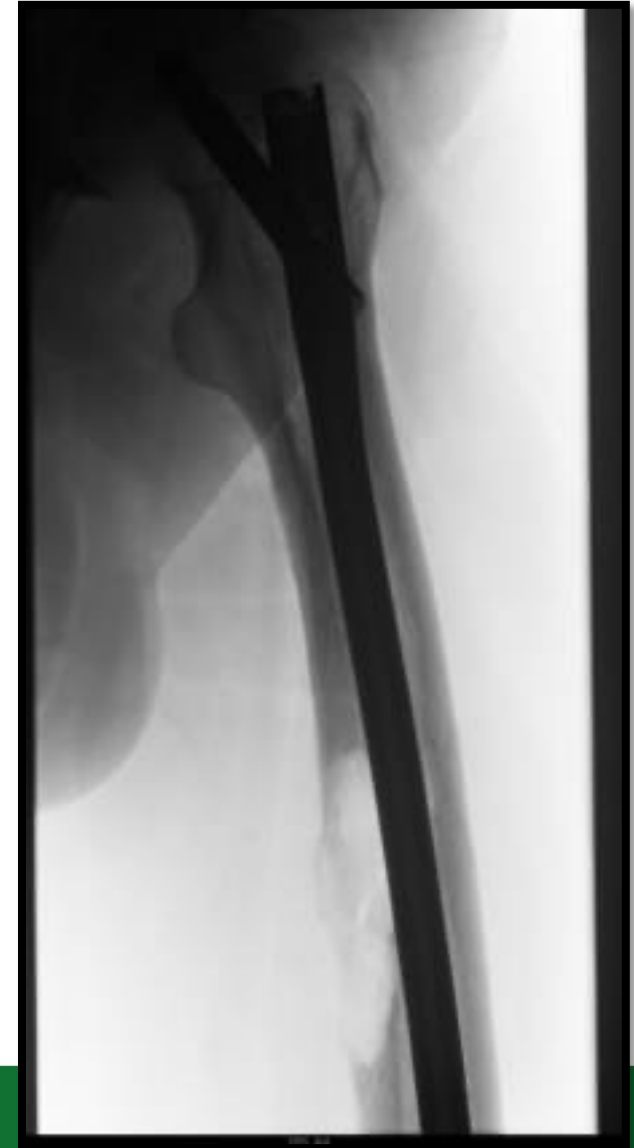

Patient 1

Lytic recurrence – metastatic renal cell carcinoma



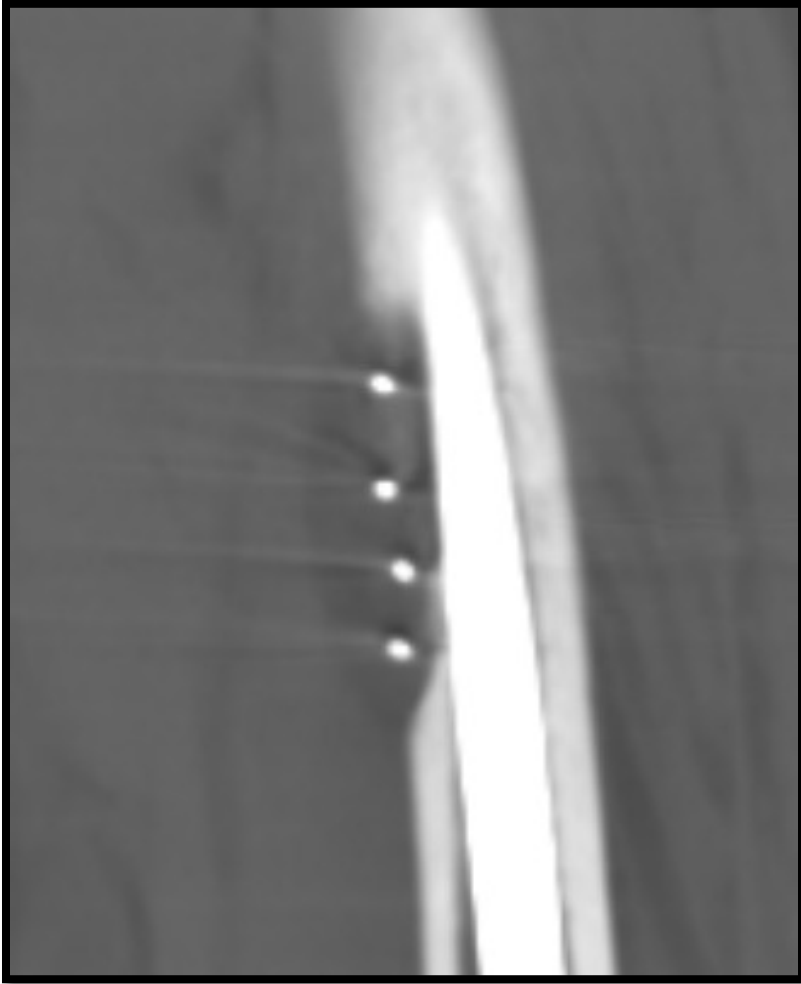

Patient 1

Follow up – 1 year post treatment



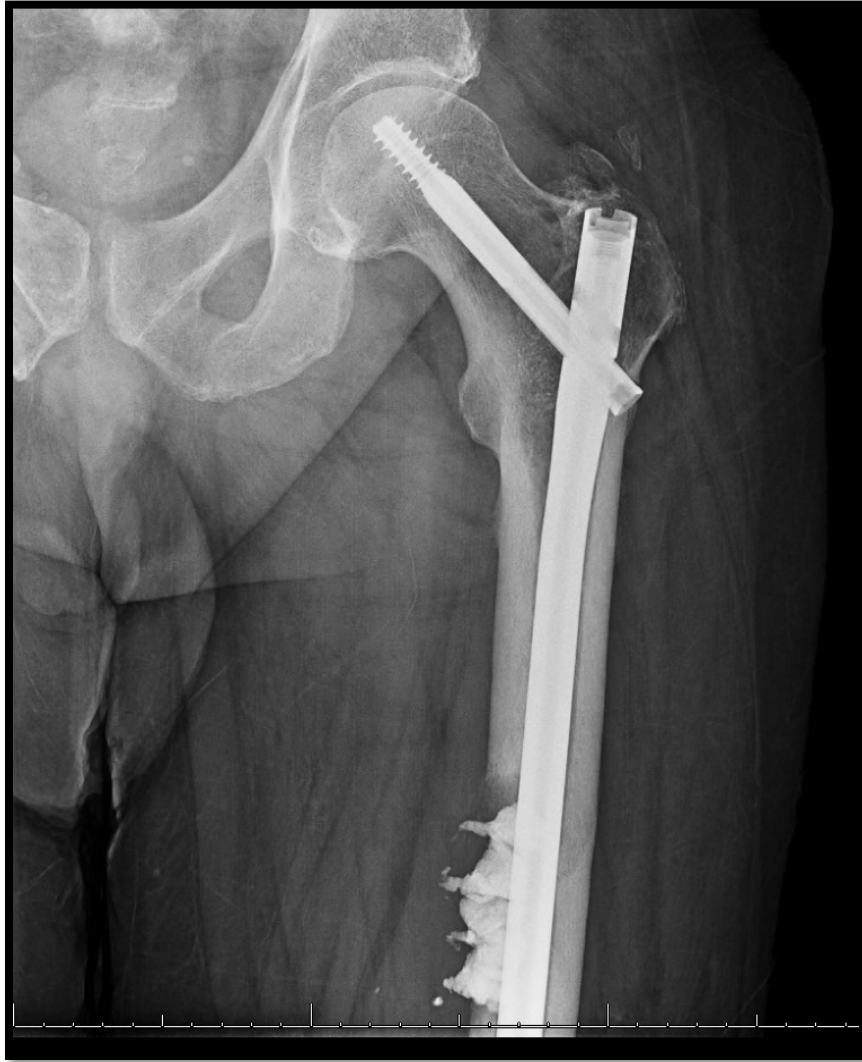

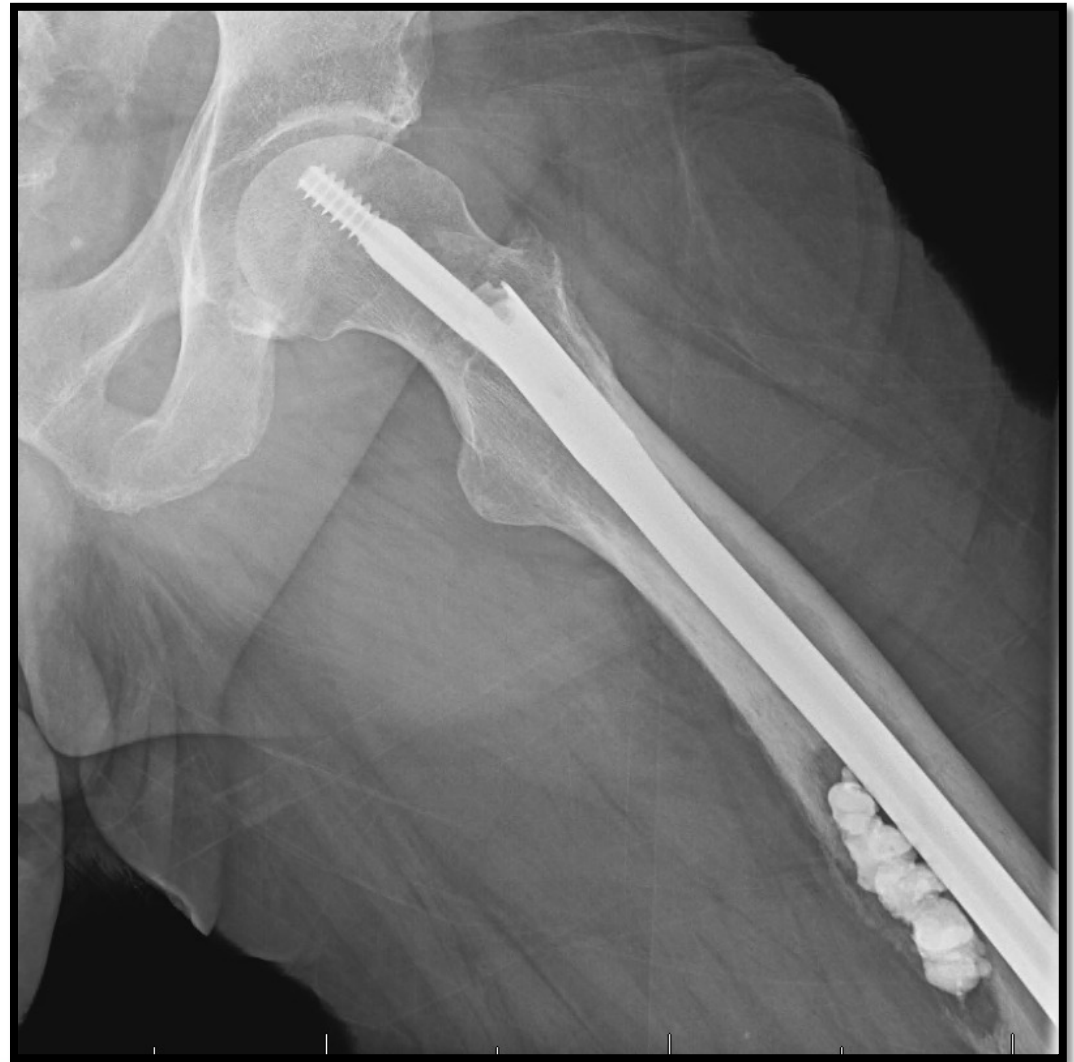

Patient 2

Lytic recurrence – multiple myeloma



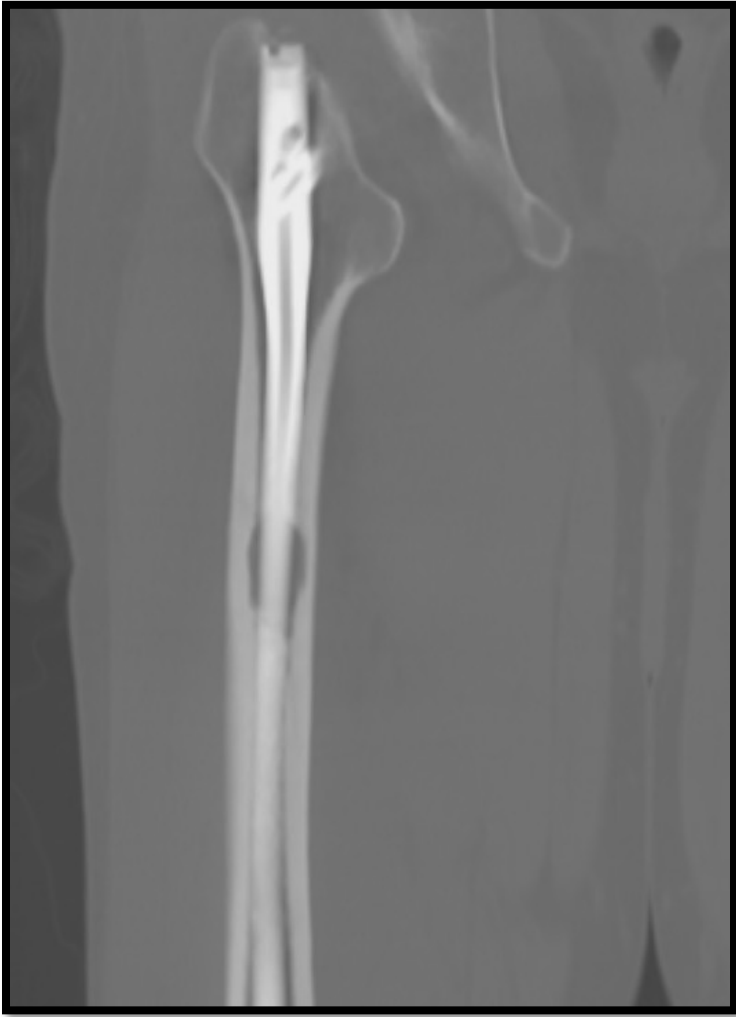

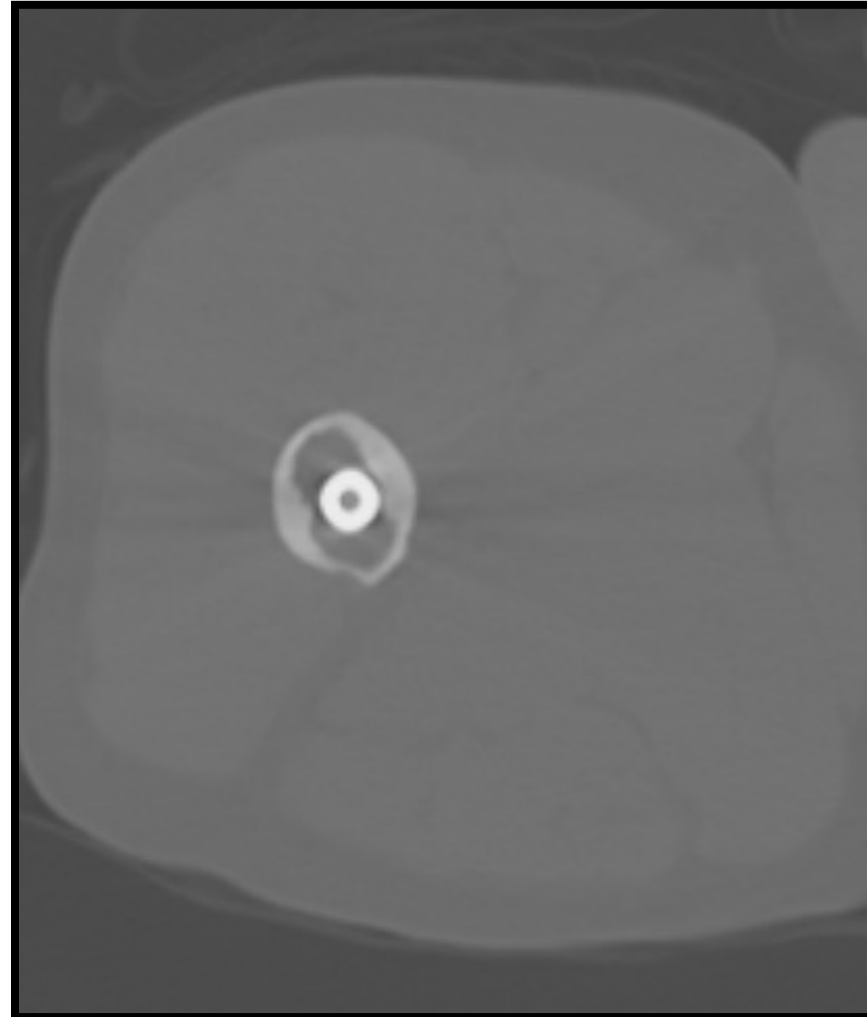

Patient 2

Lytic recurrence – multiple myeloma



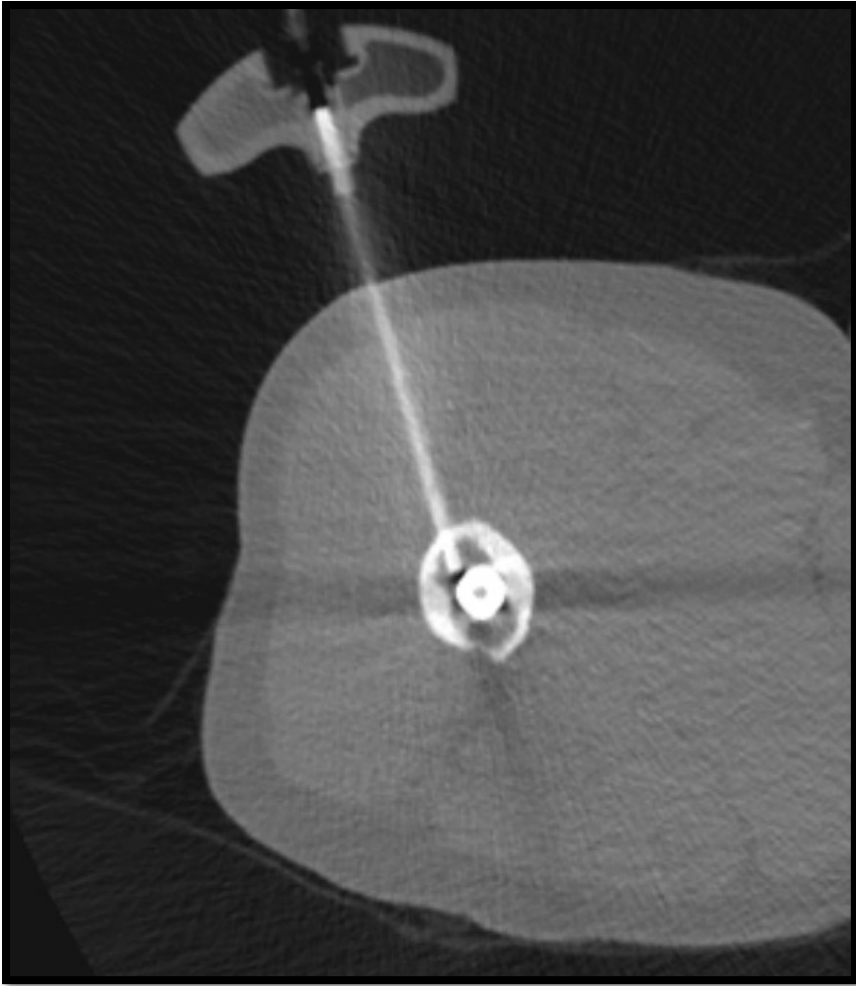

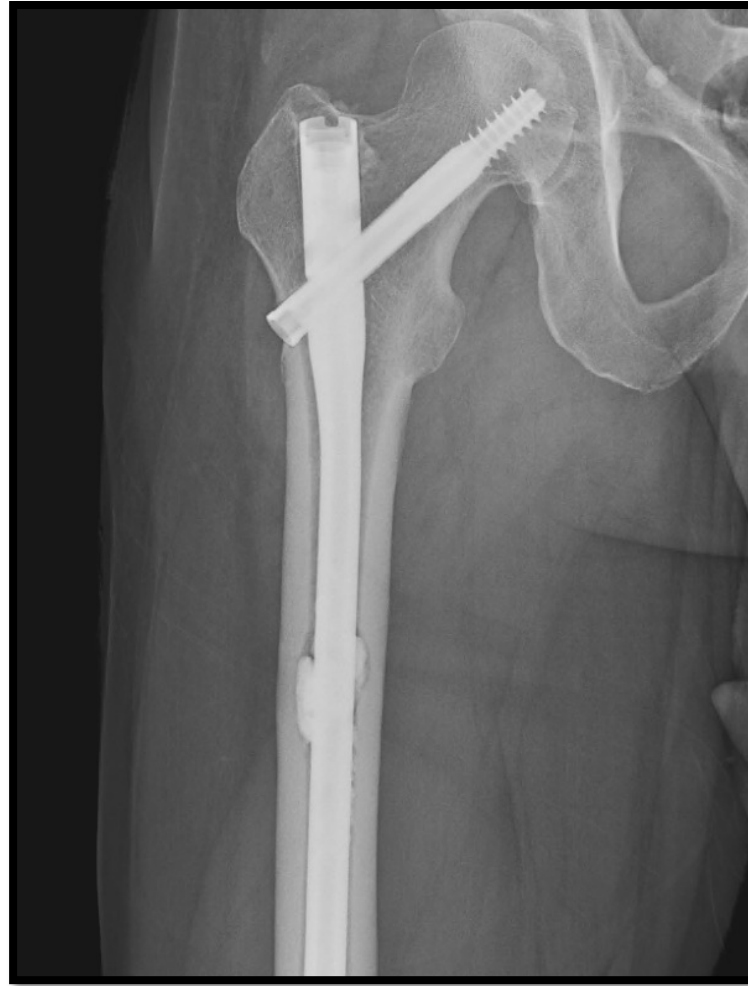

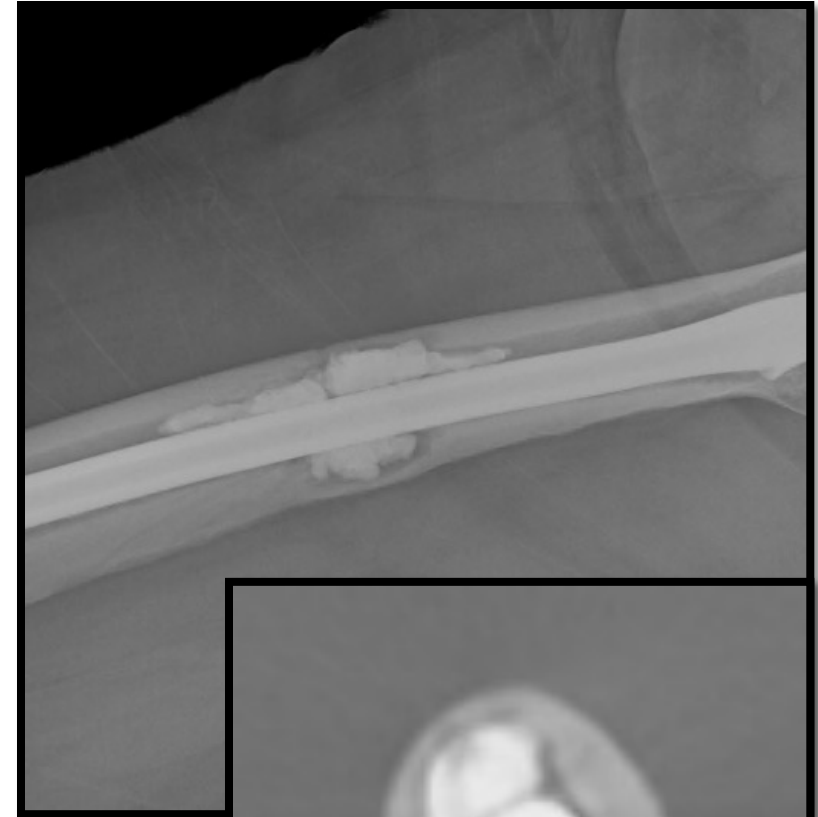

Patient 3

Lytic recurrence – Multiple myeloma



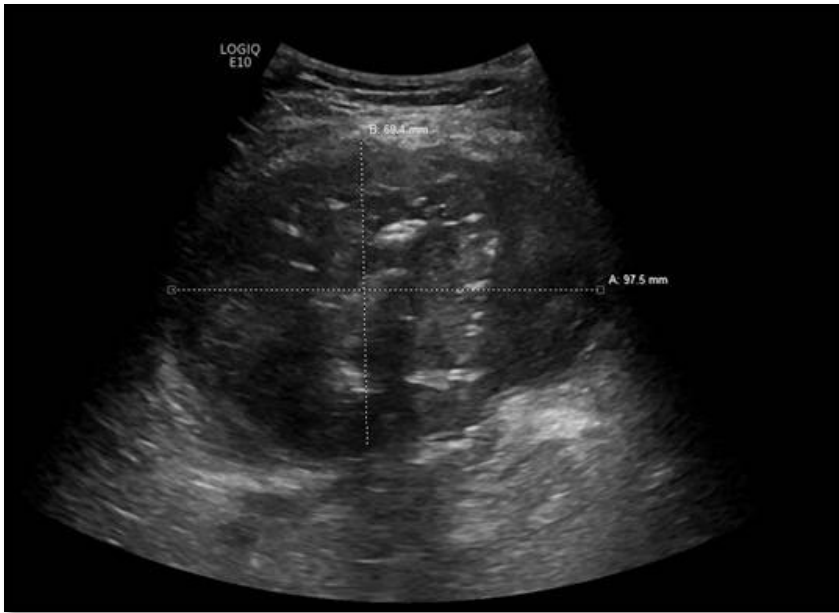

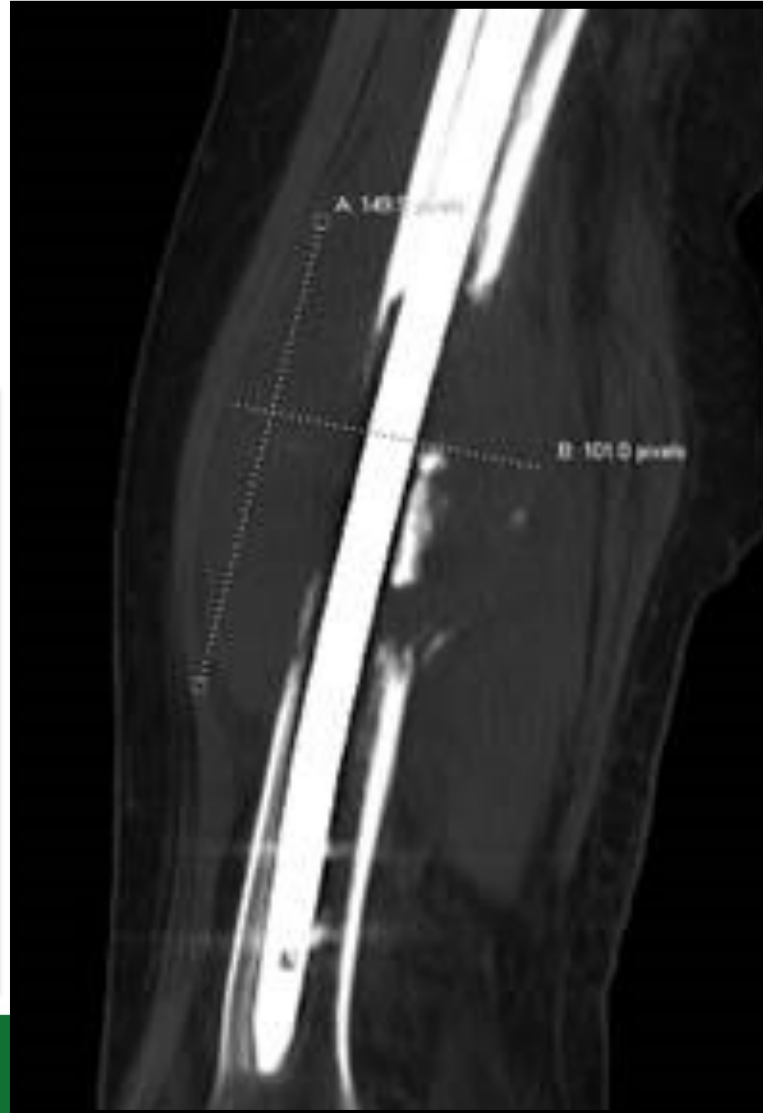

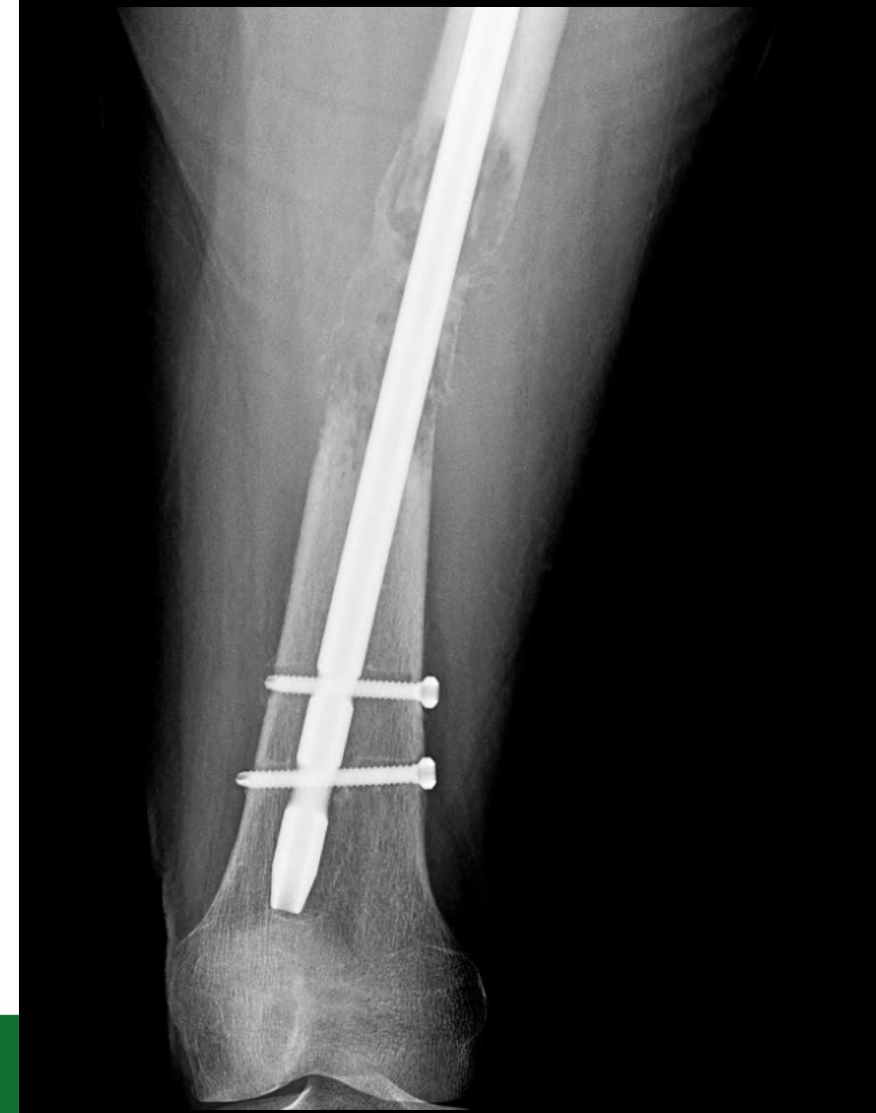

Patient 3

Lytic recurrence – Multiple myeloma

